

APPENDIX H

THE MAJOR SKELETAL MUSCLES OF THE HUMAN BODY

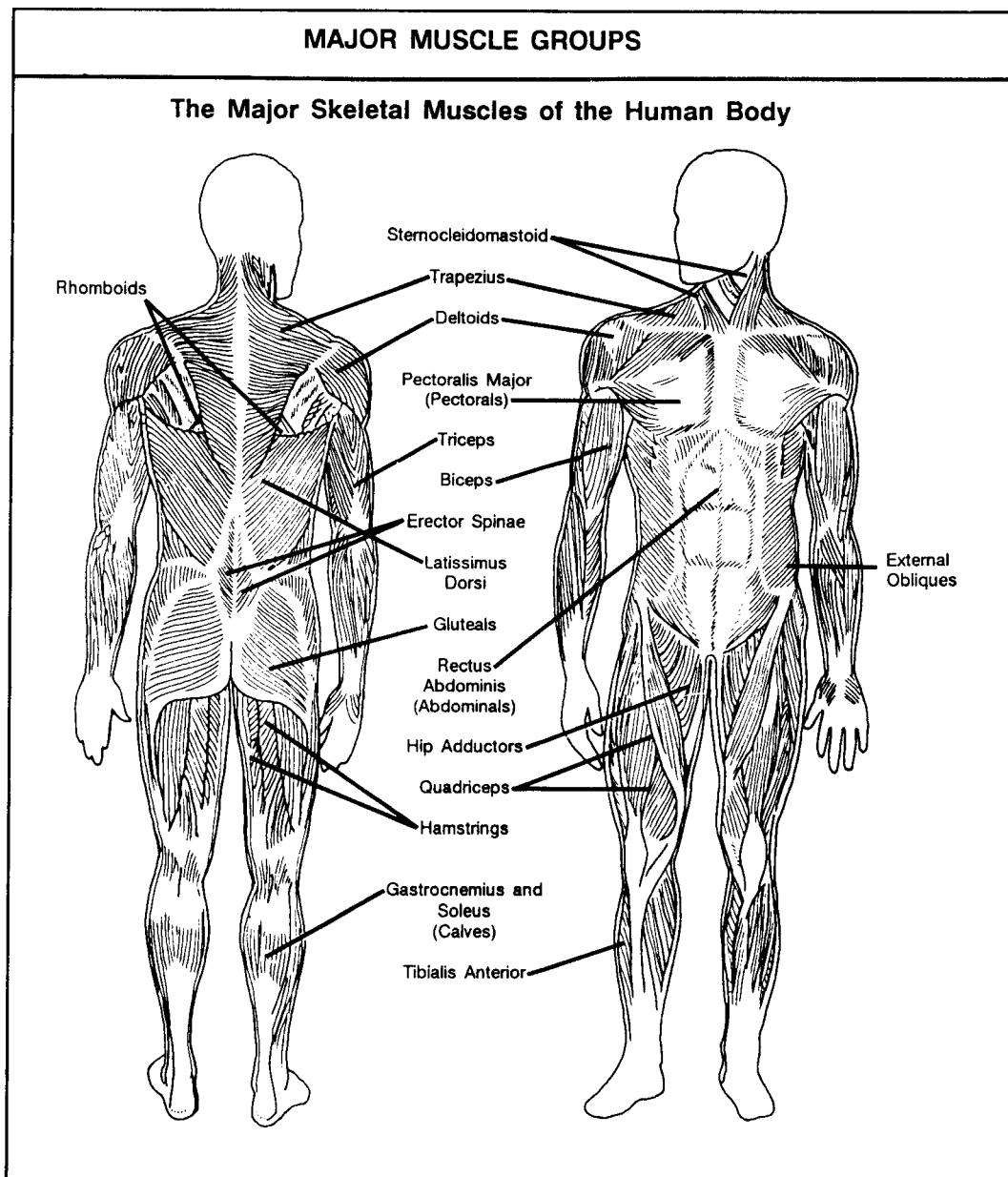

Figure H-1

The iliopsoas muscle (a hip flexor) cannot be seen as it lies beneath other muscles. It attaches to the lumbar vertebrae and the femur.